# Transvaginal Ultrasound



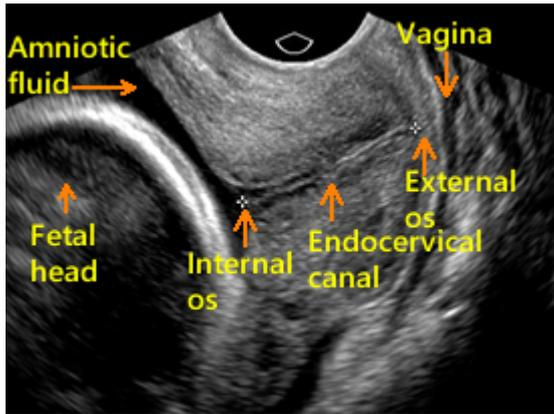

**Related posts:**

**Dextro-Transposition of the Great Arteries**

**Tetralogy of Fallot: Imaging Considerations**

**Abnormal Urinary System Videos**